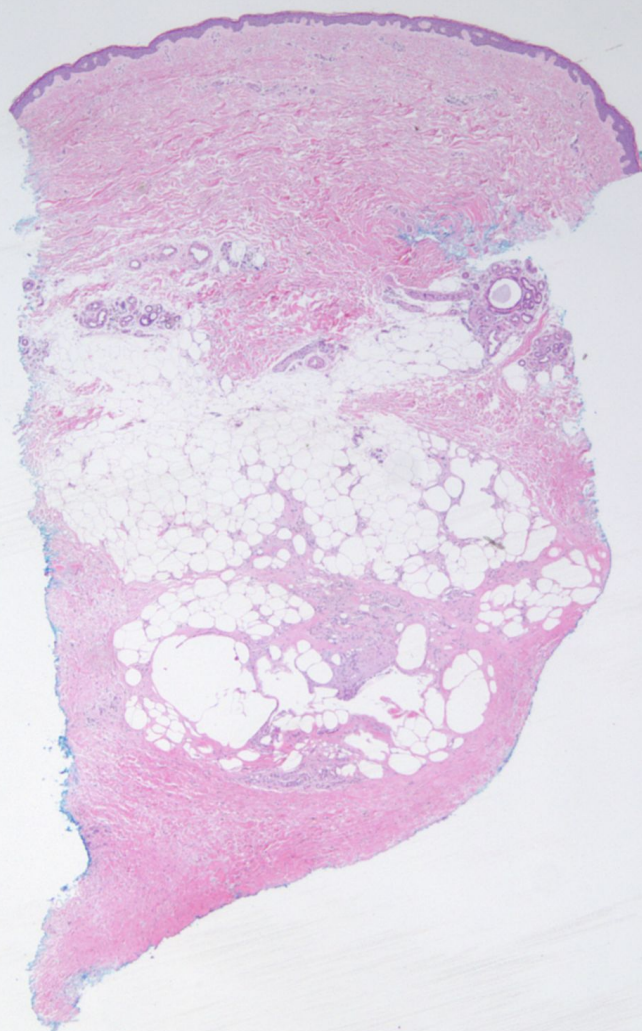
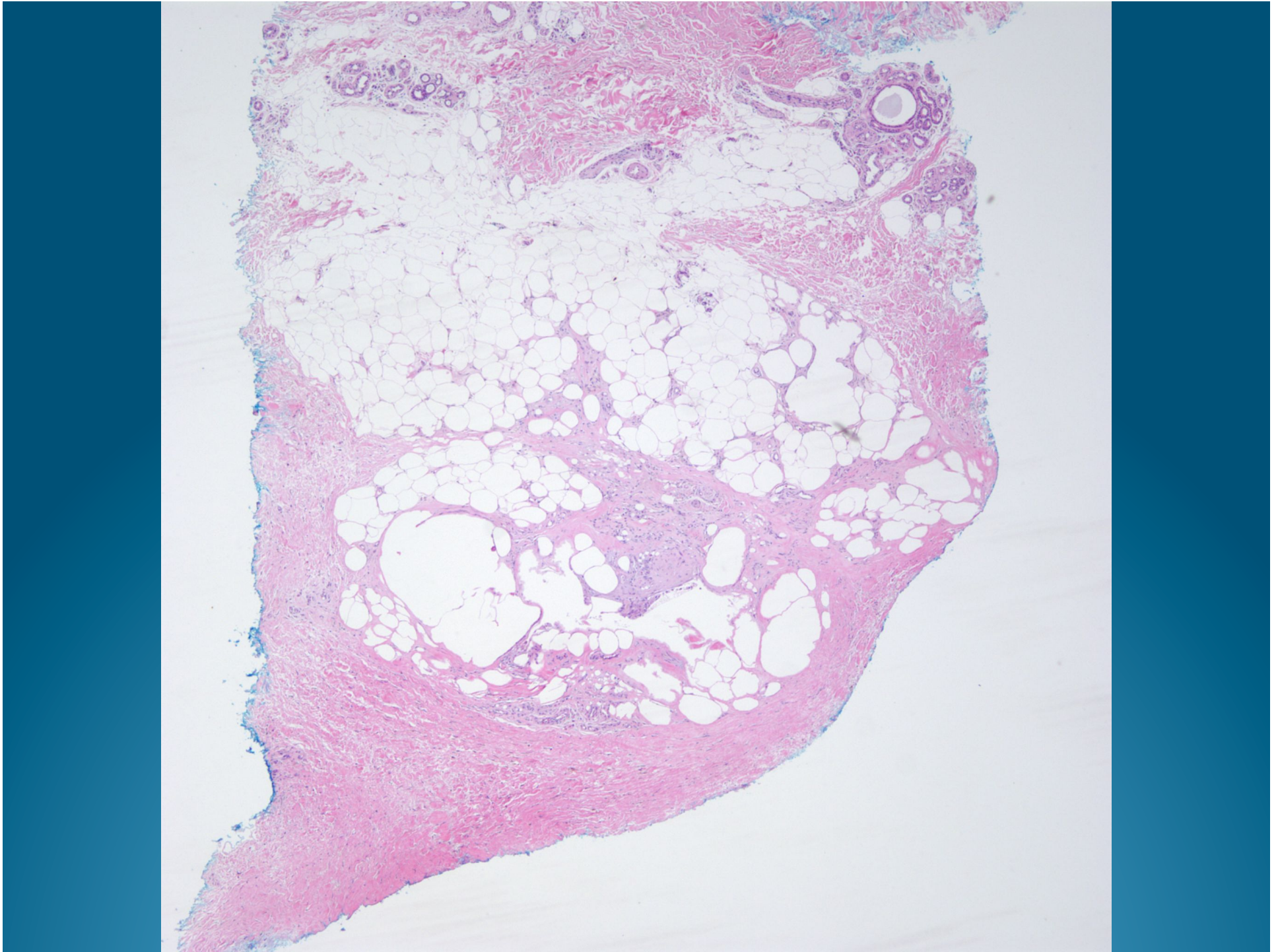
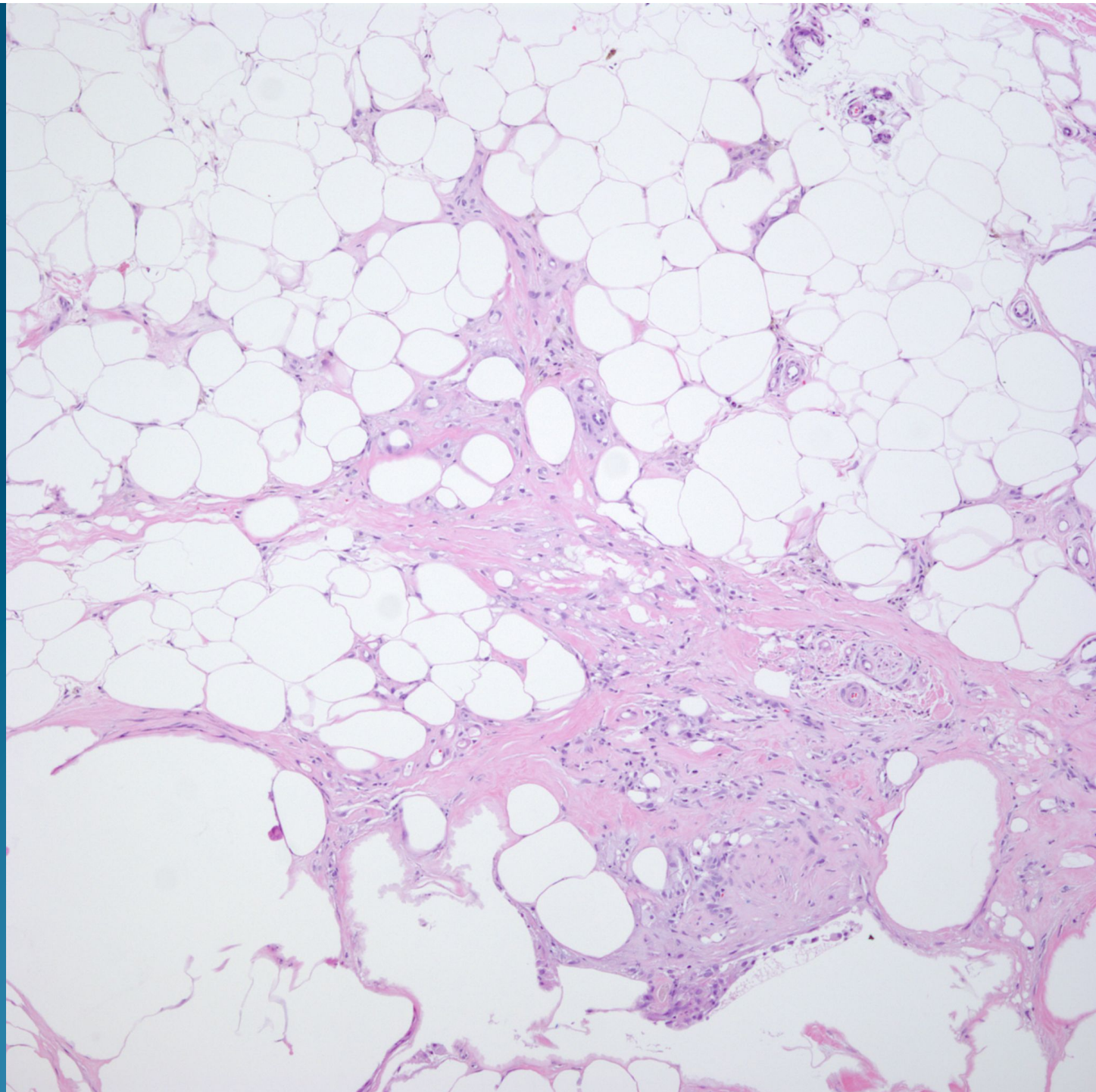
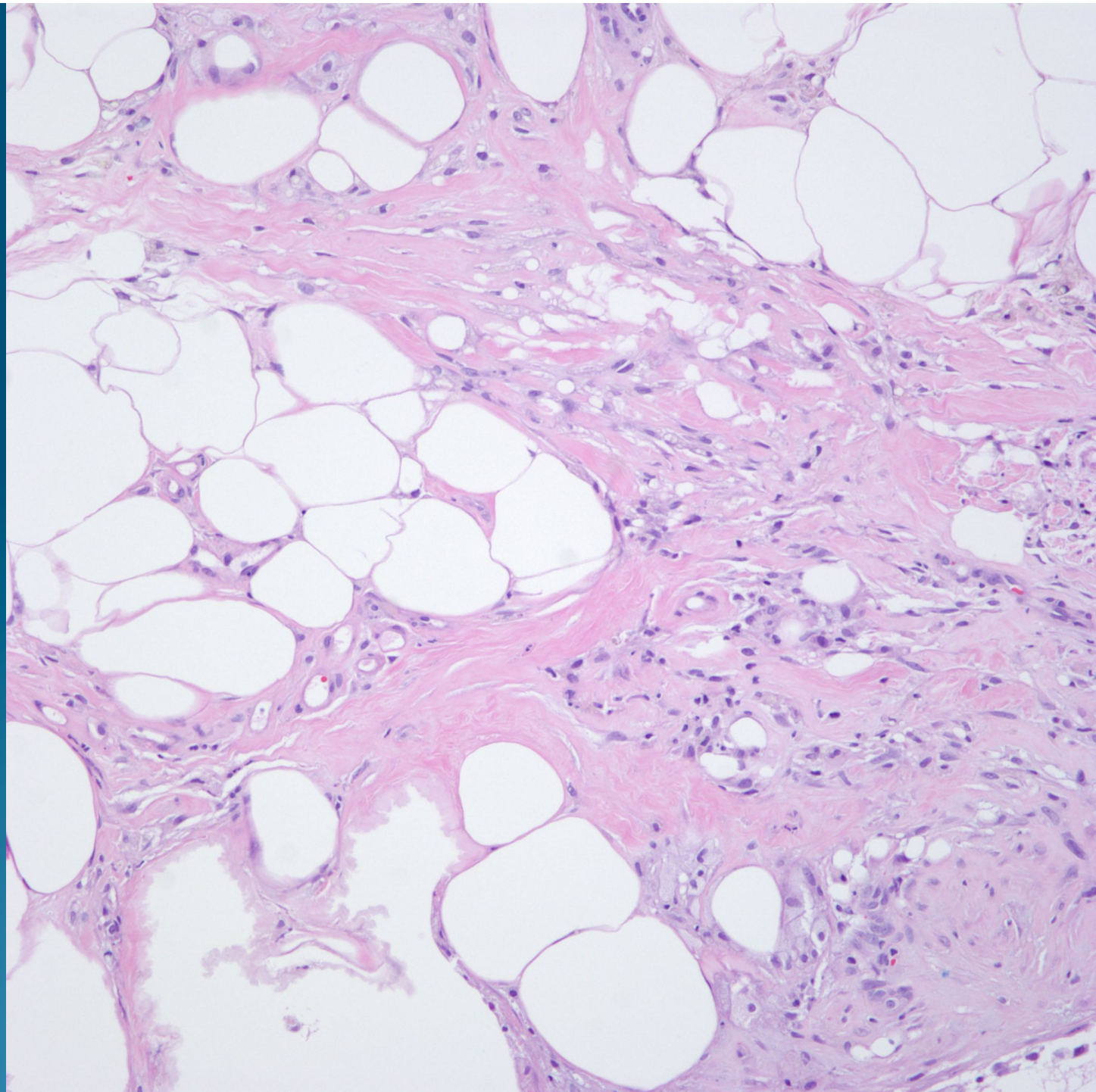
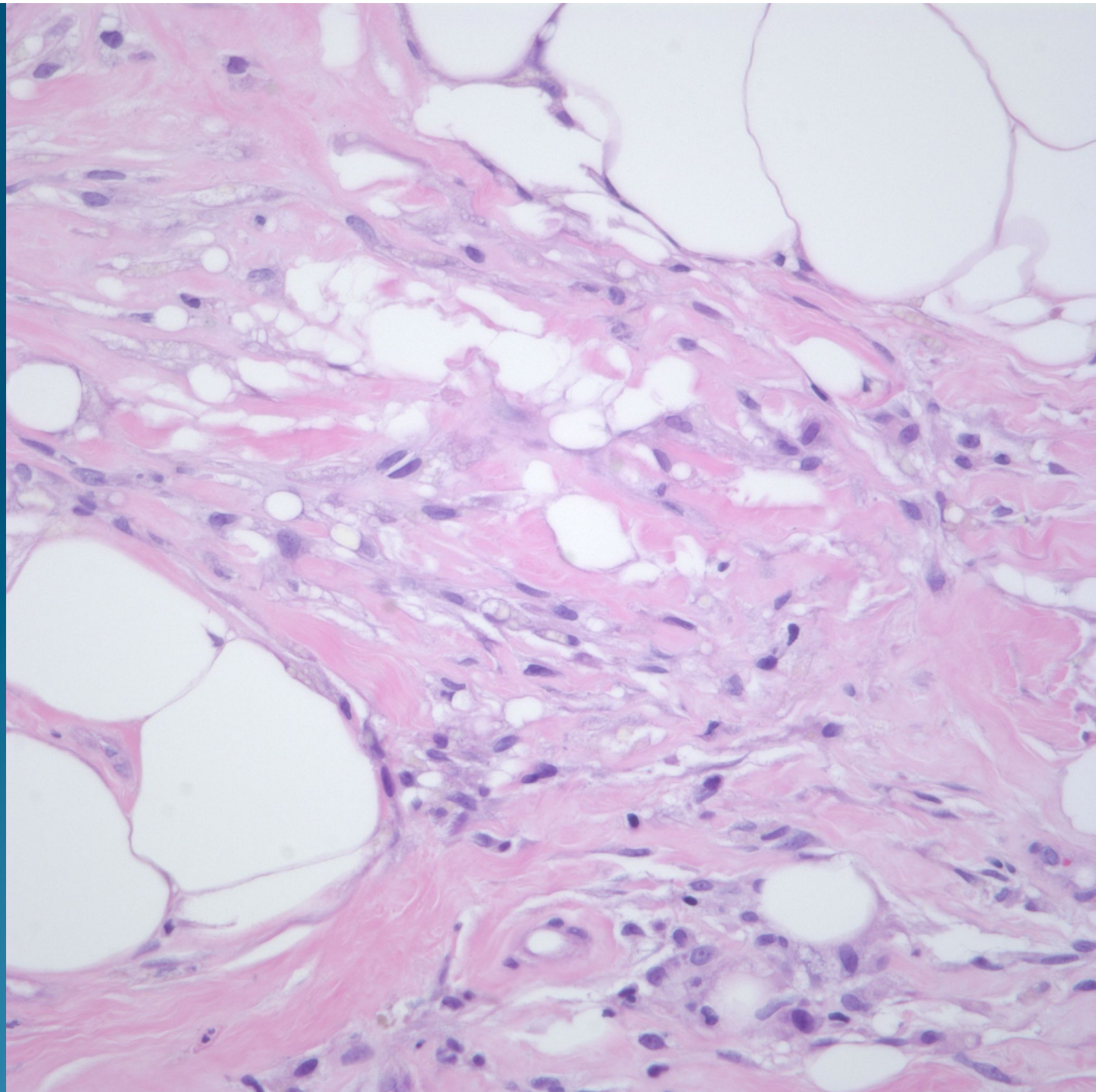






Lipodermatosclerosis

Septal
fibrosis
Extending
into
lobule



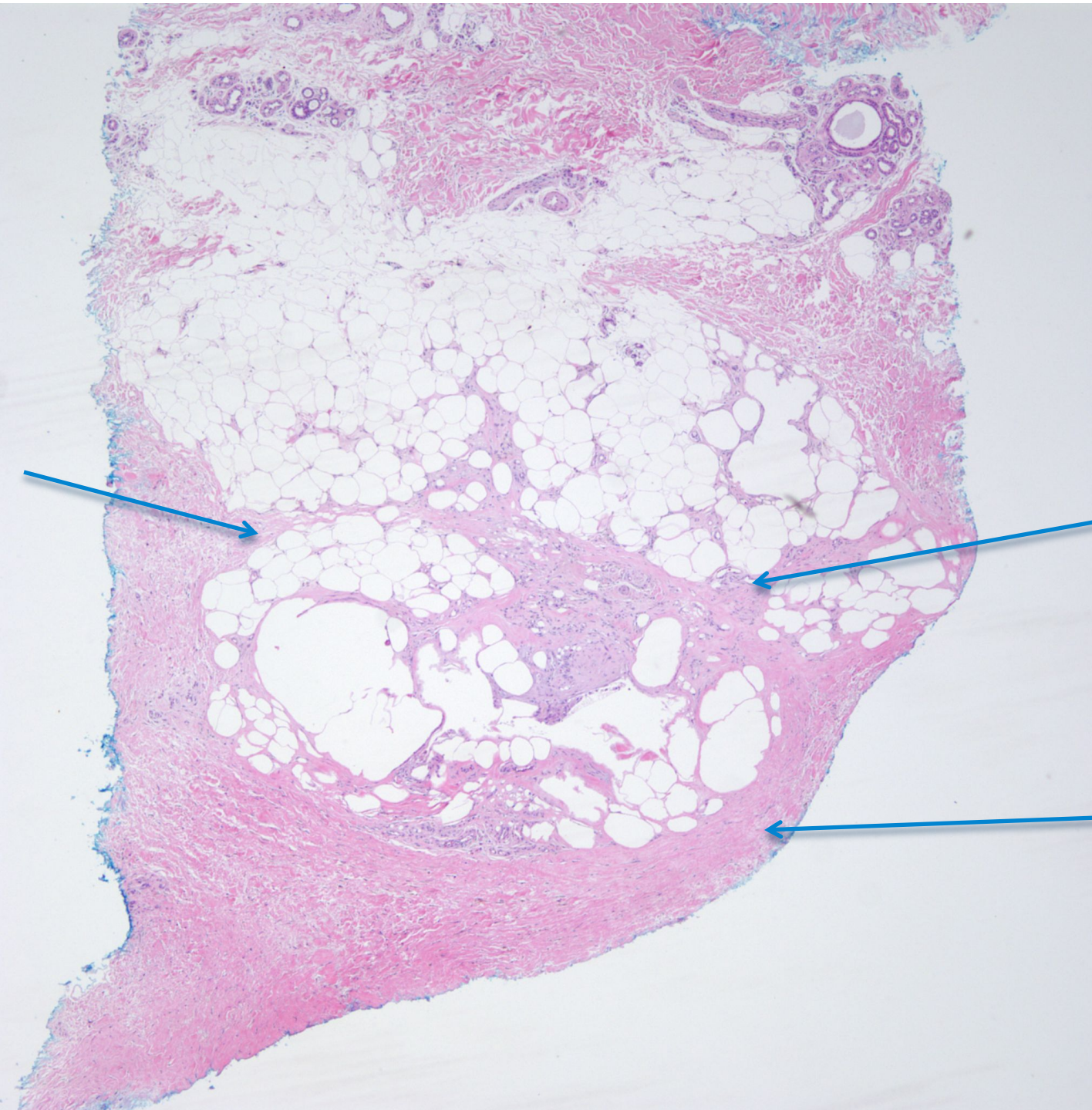

Fat
necrosis

Minimal
Inflamma-
tion